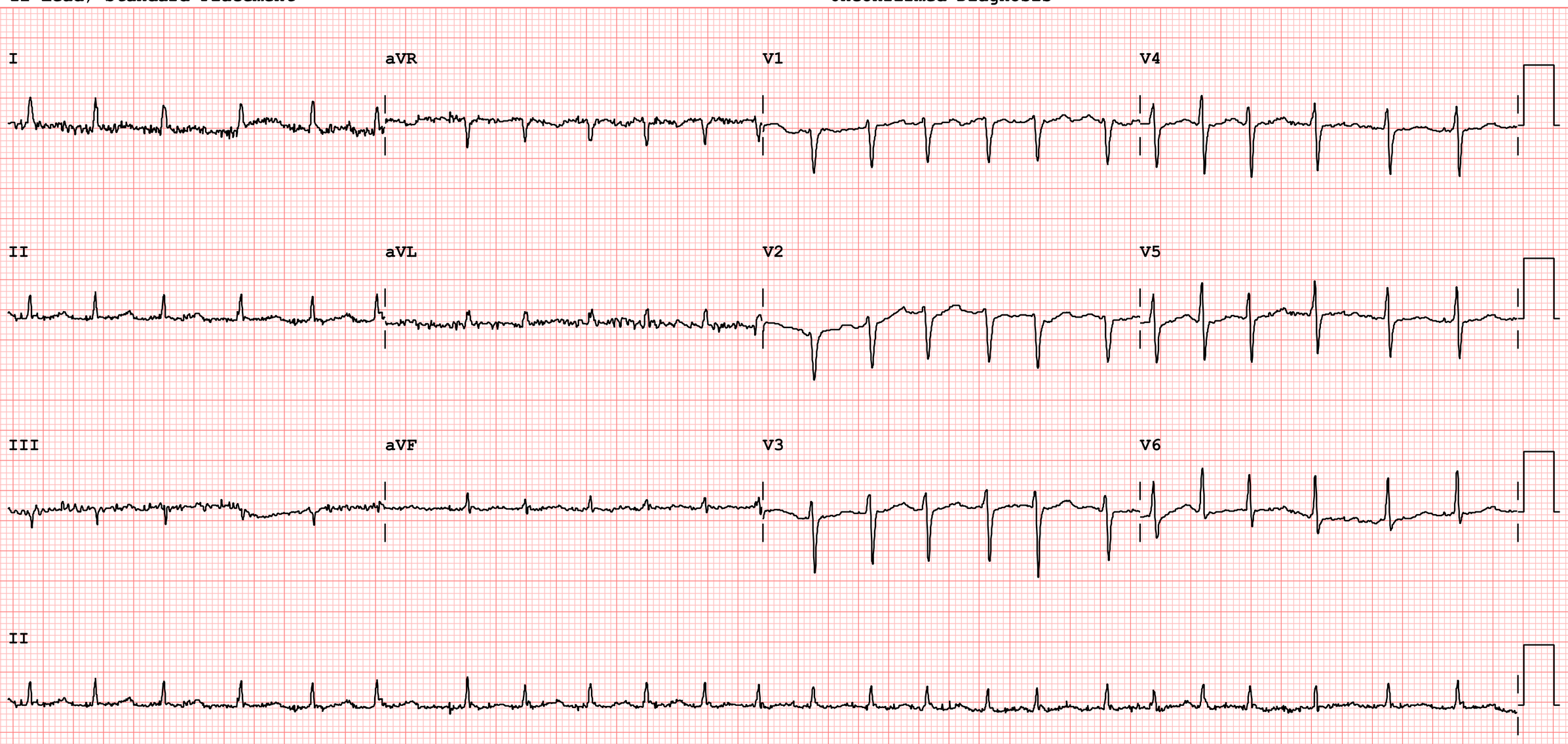
SHAGANTI VENKAYAMMA 24/08/2020 12:22:32

65 Years Female SRINIVASA HEART CENTRE,HNK,WGL.

Rate	145	. ATRIAL FIBRILLATION	V-rate 99-192, irreg A-activity
RR	414	. VENTRICULAR PREMATURE COMPLEX	V complex w/ short R-R interval
PR		. LOW VOLTAGE, EXTREMITY LEADS	all extremity leads <0.5mV
QRSD	106		
QT	311		
QTcB	483		
QTcF	417		
--AXIS--			
P			
QRS	21		
T	42		

- ABNORMAL ECG -

12 Lead; Standard Placement Unconfirmed Diagnosis



Device: Speed: 25 mm/sec Limb: 10 mm/mV Chest: 10.0 mm/mV F 60~ 0.15-150 Hz 100B CL P?